

Anatomy Pathways™ for VH Dissector™

Muscular System – Mastication & Tongue Muscles



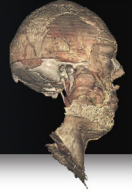

Identify the following structures in the images below.
(Some structures may be visible in more than one image.)

masseter • temporalis • lateral pterygoid • medial pterygoid • buccinator
tongue muscles • intrinsic muscle • lingual muscle • extrinsic muscles
genioglossus muscle • hyoglossus muscle • styloglossus muscle

