

Anatomy Pathways™ for VH Dissector™

Muscular System – Muscles of Facial Expression



Identify the following structures in the images below.

(Some structures may be visible in more than one image.)

- frontal belly of occipitofrontalis • epicranial (galea) aponeurosis
- occipital belly of occipitofrontalis • orbicularis oculi
- zygomaticus muscles (major & minor) • levator labii superioris • orbicularis oris
- risorius • corrugator supercilli • buccinator • depressor labii inferioris
- mentalís • depressor anguli oris • platysma



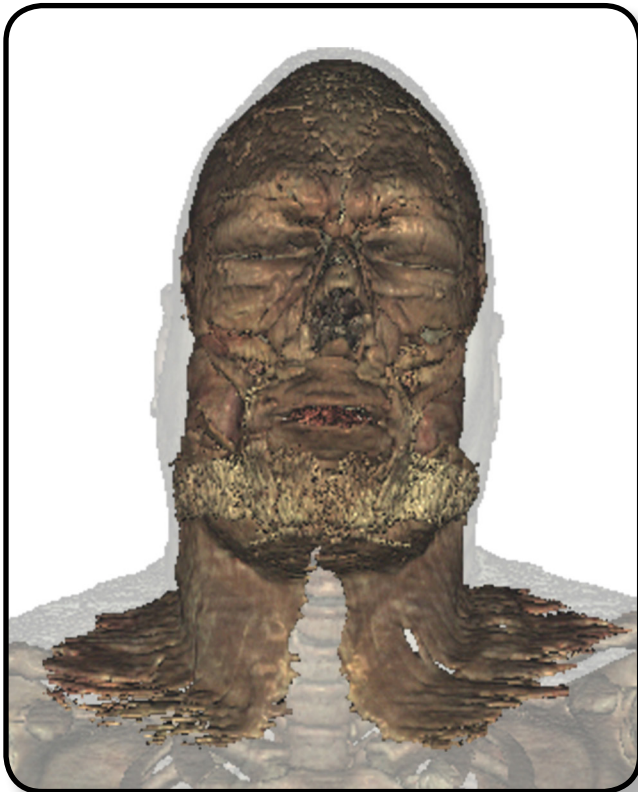

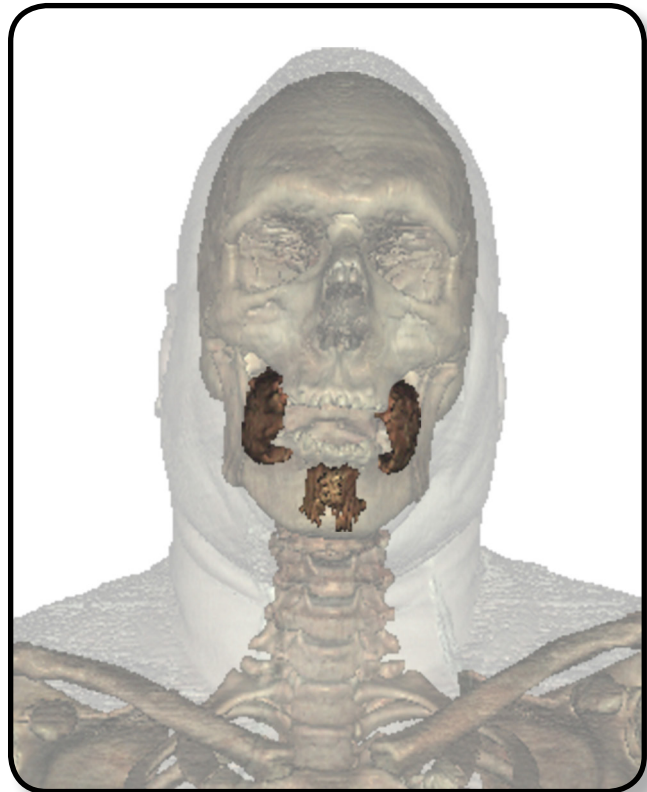

What is the *epicranius*?
